

## Administration Case Report With EXPAREL

This case report represents the individual experience of Dr Scott A. Sigman and is intended to demonstrate his methodology for using EXPAREL in a specific orthopedic procedure.

Pacira Pharmaceuticals, Inc. recognizes that there are alternative methodologies for administering local anesthetics, as well as individual patient considerations when selecting the dose for a specific procedure.

EXPAREL is indicated for single-dose infiltration in adults to produce postsurgical local analgesia and as an interscalene brachial plexus nerve block to produce postsurgical regional analgesia. Safety and efficacy have not been established in other nerve blocks.

### CASE INFORMATION

<b>Physician Name</b>	Scott A. Sigman, MD
<b>Affiliation</b>	Orthopedic Surgeon Lowell General Hospital, Lowell, MA
<b>Surgical Case Performed</b>	Quadricep tendon ACL arthroscopic reconstruction
<b>Inpatient or Outpatient Procedure</b>	Outpatient

### PATIENT CHARACTERISTICS

<b>Gender</b>	Male
<b>Age</b>	26 years
<b>Patient History and Characteristics</b>	Patient had a history of substance use disorder and sought out Dr Sigman for opioid minimization strategy
<b>Pathology</b>	ACL tear

### PROCEDURAL DETAILS

<b>Incision Size</b>	Midline 4-cm incision
<b>Preoperative Analgesics Used</b>	PO celecoxib 400 mg IV acetaminophen 1 g
<b>Intraoperative Analgesics Used</b>	20 mL of 0.25% bupivacaine HCl for short-term local analgesia 60 mL of expanded EXPAREL for local tissue infiltration

**Dose of EXPAREL and Total Volume Used**

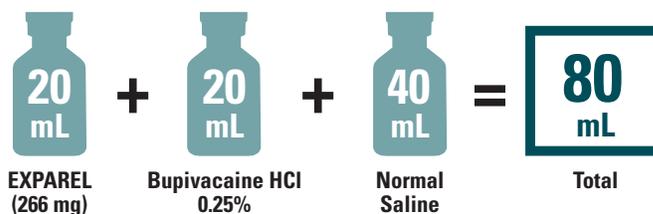

ACL, anterior cruciate ligament; IV, intravenous; PO, by mouth.

The recommended dose of EXPAREL is based on the size of the surgical site, the volume required to cover the area, and individual patient factors that may impact the safety of an amide local anesthetic. The maximum dose of EXPAREL should not exceed 266 mg.

EXPAREL can be administered unexpanded (20 mL) or expanded to increase volume up to a total of 300 mL (final concentration of 0.89 mg/mL [ie, 1:14 dilution by volume]) with normal (0.9%) saline or lactated Ringer's solution.

Bupivacaine HCl may be administered immediately before EXPAREL or admixed in the same syringe, as long as the ratio of the milligram dose of bupivacaine HCl to EXPAREL does not exceed 1:2. Admixing may impact the pharmacokinetic and/or physiochemical properties of EXPAREL, and this effect is concentration dependent. The toxic effects of these drugs are additive and their administration should be used with caution, including monitoring for neurological and cardiovascular effects related to local anesthetic systemic toxicity. Other than with bupivacaine, EXPAREL should not be admixed with other drugs prior to administration.

**Please see Important Safety Information on the last page and refer to the accompanying full Prescribing Information for complete Dosage and Administration information before using EXPAREL.**

## INFILTRATION NOTES

### ASSESSED THE SIZE OF THE SURGICAL SITE AND DEPTH OF TISSUE, THEN PREPARED INJECTION MATERIALS ACCORDINGLY

In this procedure, Dr Sigman determined that a total volume of 80 mL would be needed to cover the surgical site. He expanded 20 mL of EXPAREL® (bupivacaine liposome injectable suspension) with 40 mL of normal saline and then admixed 20 mL of 0.25% bupivacaine HCl. Dr Sigman added bupivacaine HCl to provide short-term local analgesia that overlapped with the long-term local analgesia provided by EXPAREL.

### DIVIDED INJECTATE INTO SYRINGES WITH NEEDLE GAUGES APPROPRIATE FOR INFILTRATION (20- TO 25-GAUGE) AND PLANNED WHICH AREAS TO INFILTRATE WITH EACH INJECTION

For this procedure, Dr Sigman divided the injectate into eight 10-mL syringes with 22-gauge needles. He then infiltrated as follows:



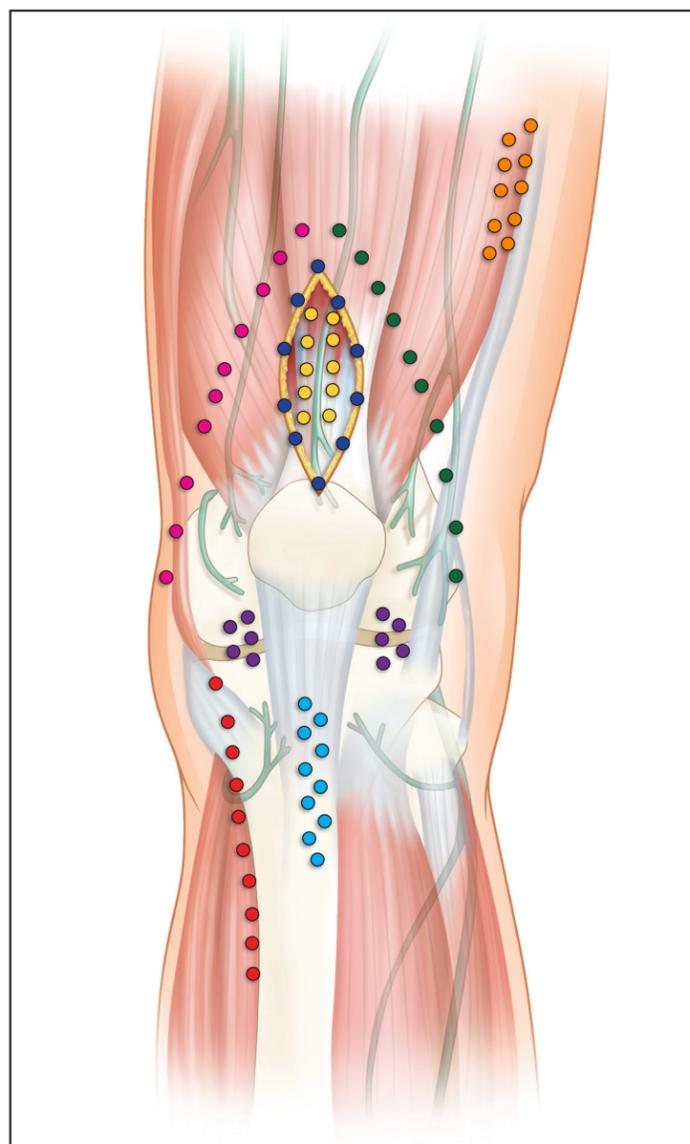

- **Step #1:**  
Quadriceps tendon
- **Step #2:**  
Subcutaneous tissue along incision
- **Step #3:**  
Femoral nerve field block (lateral)
- **Step #4:**  
Femoral nerve field block (medial)
- **Step #5:**  
Saphenous nerve field block
- **Step #6:**  
Arthroscopy portal incision sites
- **Step #7:**  
Tibial tunnel incision
- **Step #8:**  
Femoral exit pin incision

## INFILTRATION NOTES (cont)

### ■ **Step #1:**

Dr Sigman infiltrated 10 mL of expanded EXPAREL into the quadriceps tendon along the midline incision into the deep tissue.



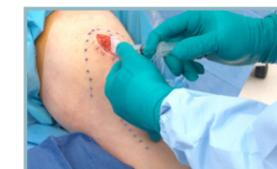

**FIGURE 1.** Quadriceps tendon

### ■ **Step #2:**

Dr Sigman infiltrated 10 mL of expanded EXPAREL into the subcutaneous tissues along the length of the incision, injecting every 1 to 1.5 cm to achieve consistent coverage throughout the soft tissue.



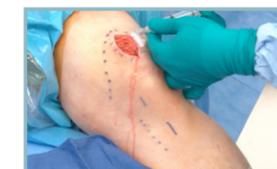

**FIGURE 2.** Subcutaneous tissue along incision

### ■ **Step #3:**

Dr Sigman infiltrated 10 mL of expanded EXPAREL in an arch across the lateral side of the patella, into the skin, soft tissue, and retinaculum. This created a field block of the anterior femoral cutaneous nerve where it branches into the intermediate and medial branches of the lateral femoral cutaneous nerve.



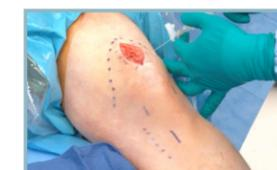

**FIGURE 3.** Femoral nerve field block

### ■ **Step #4:**

Dr Sigman infiltrated 10 mL of expanded EXPAREL in an arch across the medial side of the patella, into the skin, soft tissue, and retinaculum. This created a field block of the lateral and intermediate branches of the anterior femoral cutaneous nerve.



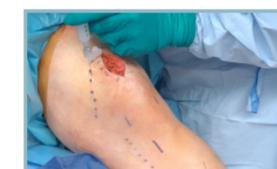

**FIGURE 4.** Femoral nerve field block

### ■ **Step #5:**

Dr Sigman infiltrated 10 mL of expanded EXPAREL along the medial aspect of the knee just below the patella, establishing a field block of the infrapatellar branch of the saphenous nerve. He infiltrated expanded EXPAREL every 1 cm.



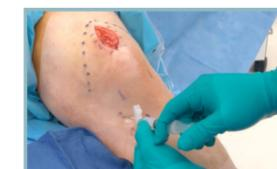

**FIGURE 5.** Saphenous nerve field block

### ■ **Step #6:**

He then infiltrated 5 mL of expanded EXPAREL into the subcutaneous tissue along each of the planned incisions for the 2 arthroscopy portals. Infiltration at these points also provided analgesia of the fat pad.



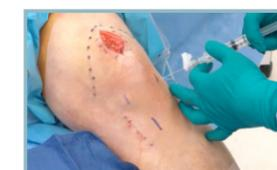

**FIGURE 6.** Arthroscopy portal incision sites

### ■ **Step #7:**

Dr Sigman infiltrated 10 mL of expanded EXPAREL around the planned site for the tibial tunnel, being sure to infiltrate into the periosteum and the subcutaneous tissues.



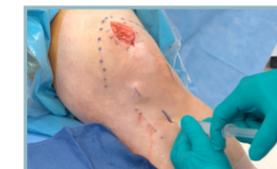

**FIGURE 7.** Tibial tunnel incision

### ■ **Step #8:**

Following removal of the femoral exit pin, Dr Sigman infiltrated 10 mL of expanded EXPAREL into the periosteum and subcutaneous tissues in that area. He infiltrated prior to placement of the instrumentation to avoid potentially cutting the eventual suture.



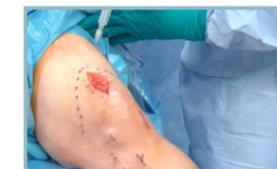

**FIGURE 8.** Femoral exit pin incision

Please see Important Safety Information on the last page and refer to the accompanying full Prescribing Information for complete Dosage and Administration information before using EXPAREL.

## INFILTRATION NOTES (cont)

### PROPER TECHNIQUE IS CRUCIAL FOR ANALGESIC COVERAGE

Dr Sigman infiltrated EXPAREL® (bupivacaine liposome injectable suspension) into all tissue layers using a moving needle technique. With a moving needle technique, the injections were spread in a fan-like pattern and occurred as the needle was both inserted and withdrawn to maximize the coverage area. This technique was systematically and meticulously repeated at each injection site, with overlapping diffusion of EXPAREL to ensure there were no gaps in analgesic coverage.



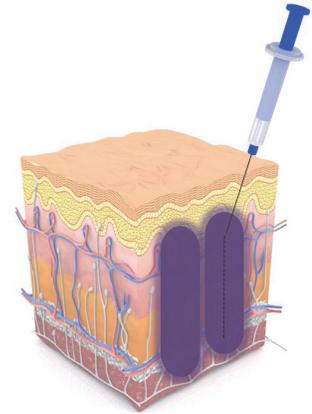

Watch Dr Sigman infiltrate with EXPAREL at [www.EXPAREL.com](http://www.EXPAREL.com)

### Important Safety Information

EXPAREL is contraindicated in obstetrical paracervical block anesthesia.

Adverse reactions reported with an incidence greater than or equal to 10% following EXPAREL administration via infiltration were nausea, constipation, and vomiting; adverse reactions reported with an incidence greater than or equal to 10% following EXPAREL administration via interscalene brachial plexus nerve block were nausea, pyrexia, and constipation.

If EXPAREL and other non-bupivacaine local anesthetics, including lidocaine, are administered at the same site, there may be an immediate release of bupivacaine from EXPAREL. Therefore, EXPAREL may be administered to the same site 20 minutes after injecting lidocaine.

EXPAREL is not recommended to be used in the following patient population: patients <18 years old and/or pregnant patients.

Because amide-type local anesthetics, such as bupivacaine, are metabolized by the liver, EXPAREL should be used cautiously in patients with hepatic disease.

### Warnings and Precautions Specific to EXPAREL

Avoid additional use of local anesthetics within 96 hours following administration of EXPAREL.

EXPAREL is not recommended for the following types or routes of administration: epidural, intrathecal, regional nerve blocks **other than interscalene brachial plexus nerve block**, or intravascular or intra-articular use.

The potential sensory and/or motor loss with EXPAREL is temporary and varies in degree and duration depending on the site of injection and dosage administered and may last for up to 5 days, as seen in clinical trials.

### Warnings and Precautions for Bupivacaine-Containing Products

**Central Nervous System (CNS) Reactions:** There have been reports of adverse neurologic reactions with the use of local anesthetics. These include persistent anesthesia and paresthesia. CNS reactions are characterized by excitation and/or depression.

**Cardiovascular System Reactions:** Toxic blood concentrations depress cardiac conductivity and excitability which may lead to dysrhythmias, sometimes leading to death.

**Allergic Reactions:** Allergic-type reactions (eg, anaphylaxis and angioedema) are rare and may occur as a result of hypersensitivity to the local anesthetic or to other formulation ingredients.

**Chondrolysis:** There have been reports of chondrolysis (mostly in the shoulder joint) following intra-articular infusion of local anesthetics, which is an unapproved use.

**Disclosure:** Dr Sigman is a paid consultant for Pacira Pharmaceuticals, Inc.